THE EFFECT OF ENDOSULFAN ON LACTIC DEHYDROGENASE ENZYME SYSTEM IN LIVER OF MUS MUSCULUS : A HISTOCHEMICAL STUDY

Ergül Belge Kurutaş¹, Figen Doran², Harun Çıralık³

Sütçü İmam University, Faculty of Medicine, Departments of Biochemistry¹ and Pathology³, Kahramanmaras, Çukurova University, Faculty of Medicine, Department of Pathology², Adana, Turkey

Aim: Endosulfan is an important toxic agent which generates free oxygen radicals in liver. In Çukurova region, some relation between the incidence of toxic injury to liver and widespread use of endosulfan has been suggested. Since endosulfan is a frequently used pesticide, it was planned to investigate whether endosulfan could do liver injury and increase lactic dehydrogenase in liver.

Methods: Sixty mature (30 controls, 30 experimental) Mus musculus, weighing between 23-40 g, obtained from Medical Experimental Surgery Research Center of Çukurova University, were utilized in this study. The effects of oral administration of endosulfan (0.24 mg per 100 g body weight) daily for 90 days (short term) and 180 days (long term) were investigated.

Results: At the end of the experimental period, no effect on body weights but an increase on liver weight and hepato/somatic index were observed in both short and long terms. On microscopic examination, livers of experimental groups exhibited severe damage histopathologically. On the other hand, livers of the same group, particularly in long term oral endosulfan administered mice, demonstrated some toxic changes and high levels of lactic dehydrogenase activity with enzyme histochemical method.

Conclusion: The exposure to endosulfan in mice caused liver tissue damage histologically, this was also demonstrated by hepatic/somatic index and increased levels of liver LDH assesed with histochemical method.

Key words: Endosulfan, mus musculus, lactic dehydrogenase, enzyme histochemistry

Eur J Gen Med 2006;3(4):148-151

INTRODUCTION

Endosulfan is an important environmental pollutant which is a pesticide of organochlorine. Primary site of organochlorine storage in the body is adipose tissue. It is metabolized in the liver as a lipophilic xenobiotic to hepatotoxic intermediates by monooxygenase systems which cause oxidative stress (1). Free radicals generated during oxidative stress cause lipid peroxidation of cell membranes which is in turn prevented by antioxidant enzymes (2-4). Endosulfan alters the activities of lactic dehydrogenase, glucose-6-phosphate dehydrogenase and alkaline phosphatase, and decreases mitochondrial energy production in mice (5).

Lactic dehydrogenase (LDH; 1.1.1.27) is a hydrogen transferring enzyme that catalyzes

Correspondence: Dr. Harun Ciralik KSU Medical Faculty, Hastane Cad. Yoruk Selim Mah. No: 25 46100 Kahramanmaras/Turkey Phone: 903442212337 Fax: 903442212371 E-mail: hciralik@yahoo.com the oxidation of L- lactate to pyruvate with the mediation of NAD⁺ as hydrogen acceptor. LDH activity is present in all cells of the body and is invariably found only in the cytoplasm of the cells (6).

In Cukurova region, some relation between the incidence of toxic injury to the liver and widespread use of endosulfan has been suggested but we have not founded any paper, about the widespread use of endosulfan in Çukurova region. We could not find any study on this subject in the literature. Liver histology and LDH enzyme was investigated in mice (Mus musculus) exposed to endosulfan by enzyme histochemical method.

Groups	Liver weights (g)			HSI		
	mean ±SD	median	range	mean±SD	median	range
Control (n:30)	0.742 ± 0.208	0.747	0.95	0.021 ± 0.007	0.021	0.03
Experimental groups						
Group I (n:15)	*1.144±0.296	1.197	1.23	*0.034±0.010	0.036	0.04
Group II (n:15)	*1.179±0.270	1.104	0.95	*0.035±0.010	0.034	0.04
*Liver weights and HSI increased significantly in both short and long terms of exposure to endosulfan compared to						

Table 1. Liver weights and HSI in control and experimental groups.

*Liver weights and HSI increased significantly in both short and long terms of exposure to endosulfan compared to control group (p<0.05)

MATERIALS AND METHODS Animals

Sixty mature non-inbred M. musculus albino, weighing between 23 to 40 g were obtained from the Medical Sciences Experimental Research Center of the University of Çukurova. They were fed with a standard laboratory diet and tap water. Illumination was 12 hours light/dark cycle and room temperature was 22-24°C. Both experimental and control groups consisted of thirty apparently normal M. Musculus. The experimental group was further divided into two groups (Group I and II) and each group was exposed to endosulfan by oral administration (0.24 mg per 100 g body weight) daily for a 90-day (short term) and 180-day (long term) period. At the end of this period, animals were sacrificed and their livers were quickly removed and cut with a thickness of five micrometers with cryostat sectioning.

We followed the Guide for the care and use of laboratory animals. Besides, we obtained approval from ethic commitee

Histopathology

Liver tissues was fixed in 10% formaldehyde and processed routinely.

They were embedded in paraffin. Five μm sections were obtained, stained with Harris hematoxylene-eosin and examined under light microscope (7).

Enzyme Histochemistry

LDH was evaluated histochemically in the group I and II.

Lactic Dehydrogenase Standard Technique (7). Fixation: Unfixed cryostat sections 5-7 micrometers.

I. Sections were incubated in appropriate incubating solution at 37°C for 30-60 minutes.

II. Then transferred into 15 % formal saline for 15 minutes.

III. Washed in distilled water.

IV. Counter stain in 2 % methyl green if required

V. Washed in distilled water.

VI. Mounted in glycerin jelly.

Statistics

The SPSSX program was used for Wilcox on-Mann-Whitney rank sum test (U test). Results were expressed as the means \pm standard deviation (SD). A p value of <0.05 was considered significant.

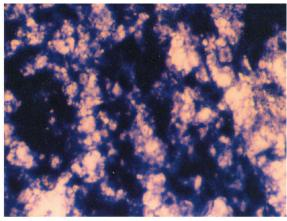

Figure 1. The effect of endosulfan on liver lactic dehydrogenase activity of group II by histochemical method.

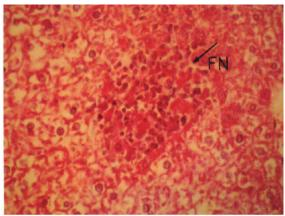

Figure 2. Liver tissues obtained from group I of Mus musculus albino mouse (Hematoxylene-Eosin x200) FN: focal necrose.



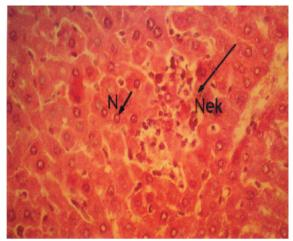

Figure 3. Liver tissues obtained from group II of Mus musculus albino mouse. (Hematoxylene-Eosin x200) NEK: necrosis of single cell, N: vesicular appearance in the nucleus of hepatocyte.

RESULTS

Toxic effects of short and long term exposure to endosulfan pesticide on the liver were observed in this study. Even though endosulfan had no significant effect on total body weight of mice (p>0.05), it increased the weight of livers and hepato/somatic index (HSI: liver weight/body weight) significantly (Table 1).

On the other hand, effects of endosulfan on the activity of lactic dehydrogenase in liver were shown by enzyme histochemical method. Lactic dehydrogenase was very dense in experimental groups compared to the control group (Figure 1).

of Microscopic examinations liver tissues of group I animals showed chronic toxic hepatitis in liver. Portal mononuclear inflammatory infiltration, some eosinophilic leucocytes and lobular inflammation (liver cell necrosis) were present (figure 2, 3). Eosinophilic material in the necrotic areas was considered as fibrin deposits There was neither neoplastic nor dysplastic changes in liver. In a certain area, cytoplasm of hepatocytes showed loss of cytoplasmic eosinophilia, this was possibly a fixation artifact. We considered that this may be due to fixation artifact.

Microscopic examinations of liver tissues of group II animals demonstrated some regenerative findings with mild hepatitis. Hepatocytes had more than one nucleus and minimal micro vesicular fatty degeneration. Additionally, crude glycogen granules were observed in hepatocytes.

DISCUSSION

Endosulfan is biotransformated bv cytochrome P450 oxygenase system in liver that produces the highly reactive free radicals which are in turn quenched by the antioxidant systems (1, 6). According to Gill et al. (8), HSI of fresh water fish, Barbus conchonius was moderately increased after 2, 3 and 4 weeks of exposure to 6.72 ppb of organochlorine insecticide endosulfan. In the experimental groups, toxic effects of endosulfan on the immune system may be manifested as changes in the weights of liver. If weight of body and tissue is negatively effected, biologic indexes may be investigated. One of the biologic indexe is hepato-somatic one. Increase of the liver weight and hepato/somatic index have been reported in pepticide given animals (9,10,11,12,13,14). Hepatic/somatic index may show toxic effects of xenobiotics (9). In accordance with this, the increase in weight of livers and HSI was significant and greatest in the long term with no change in the short term group in our study.

Histopathological degenerations were observed in livers of group I and II. Particularly, in long term, livers of experimental group demonstrated some toxic changes and high levels of lactic dehydrogenase activity with enzyme histochemical method. According to Misra et al. (15), liver LDH activity of male rats was moderately increased after 30, 60 and 90 days of exposure to 5, 10 and 25 mg/kg/day of fungicide and organochlorine pesticides. Similar observations were noted with the effects of paraquat, methidation and copper sulphate pesticides (16).

Eosinophilic material in the necrotic areas was considered as fibrin deposits. An accumulation of fibrin deposits in necrotic areas has been described in several models of liver injury (10)

Our results suggested that exposure of mice to endosulfan caused liver tissue damage revealed by increased levels of liver LDH enzyme may be an important histochemical marker for pesticide toxicity to mammals, we think this may be applicable also to human tissues.

Acknowledgement

This research was supported by Çukurova University grant no. TF. 98.6 and SBE 96.7.

REFERENCES

- Kitchin KT. An enzymatic approach to biotransformation. Meth Find Exptl Clin Pharmacol 1984;6:303-10
- 2. Kurutas EB, Tuncer I. A mouse model for evaluating the induction of liver glucose-6-phosphate dehydrogenase by halothane. Turk J Vet Anim Sci 2000;24: 511-5
- 3. Kurutas EB, Doran F, Varinli S. The refererance value of antioxidant status in erythrocyte and liver Saglıklı erkek farelerde eritrosit ve karaciger antioksidan sistemlerin referans degerleri. Turk J Vet Anim Sci 2001;25: 505-9
- Liang HCL, Shertzer HG, Nebert DW. "Oxidative stress" response in liver of a treated newborn mouse having a 1.2centimorgan deletion on chromosome 7. Biochem Biophys Res Commun 1992; 182:1160-64
- Tietz W. Fundamentals of Clinical Chemistry (Eds. CA. Burtis and ER. Ashwood) W.B. Saunders Comp. Philadelphia, London, Toronto, Montreal, Sydney, Tokyo 1999,pp:803-4
- 6. Maqvi SM, Vaishnai C. Bioaccumulative potential and toxicity of endosulfan insecticide to non-target animals. Comp Biochem Physiol 1993;105:347-61
- Bancroft JD, Stevens A. Theory and Practice of Histological Techniques. Churchill Livingstone Comp. Edinburg 1977,pp:1-15
- 8. Gill TS, Pande J, Tewart H. Effects of endosulfan on the blood and organ chemistry of freshwater fish. Ecotoxicol Enviromental Saf 1991; 21: 80-91

- 9. Gill TS, Pande J, Teward H. Effect of endosulfan on the blood and organ chemistry of freshwater fish. Ecotoxicol Enverimental Saf 1991;21: 80-91
- 10. Moulin F, Copple BL, Ganey PE, Roth RA. Hepatic and extrahepatic factors critical for liver injury during lipopolysacharide exposure. Am J Physiol Gastrointest Liver Physiol 2001;281:6:1423-31
- Hasewaga R, Cabral R, Hoshiya T, Hakoi K, Ogiso T, Boony Aphipta P, Sharia T, Ito N. Carcinogenic potential of some pesticides in a medium-term multi organ bioassay in rats. Int J Cancer 1993;54: 489-93
- 12. Wade MG, Foster WG, Younglai EV, et al. Effects of subchronic exposure to a complex mixture of persistent contaminants in male rats: systemic, immune, and reproductive effects. Toxicol Sci 2002;67:131-43
- Choudhary N, Sharma M, Verma P, Joshi SC. Hepato and nephrotoxicity in rat exposed to endosulfan. J Environ Biol 2003;24:305-8
- 14. Barlas NE. The effect of commercial and microorganism-degraded solutions of endosulfan and carbamyl on albino mice. Tr J of Zoology, 1994;18:221-6
- 15. Misra VK, Srivastava MK, Raizada RB. Testicular toxicity of fungicide and organochlorine pesticides in rat: morphological and biochemical evaluations. Ind Health 1993;31:59-67
- 16. Szbo L, Matkovich B, Barabas K, Oroszlan GY. Effects of various thiols on paraquat toxicity. Comp Biochem Physiol 1986;83:149-53